MD SAMIULLAH

26/07/2022 17:35:29

78 Years Male

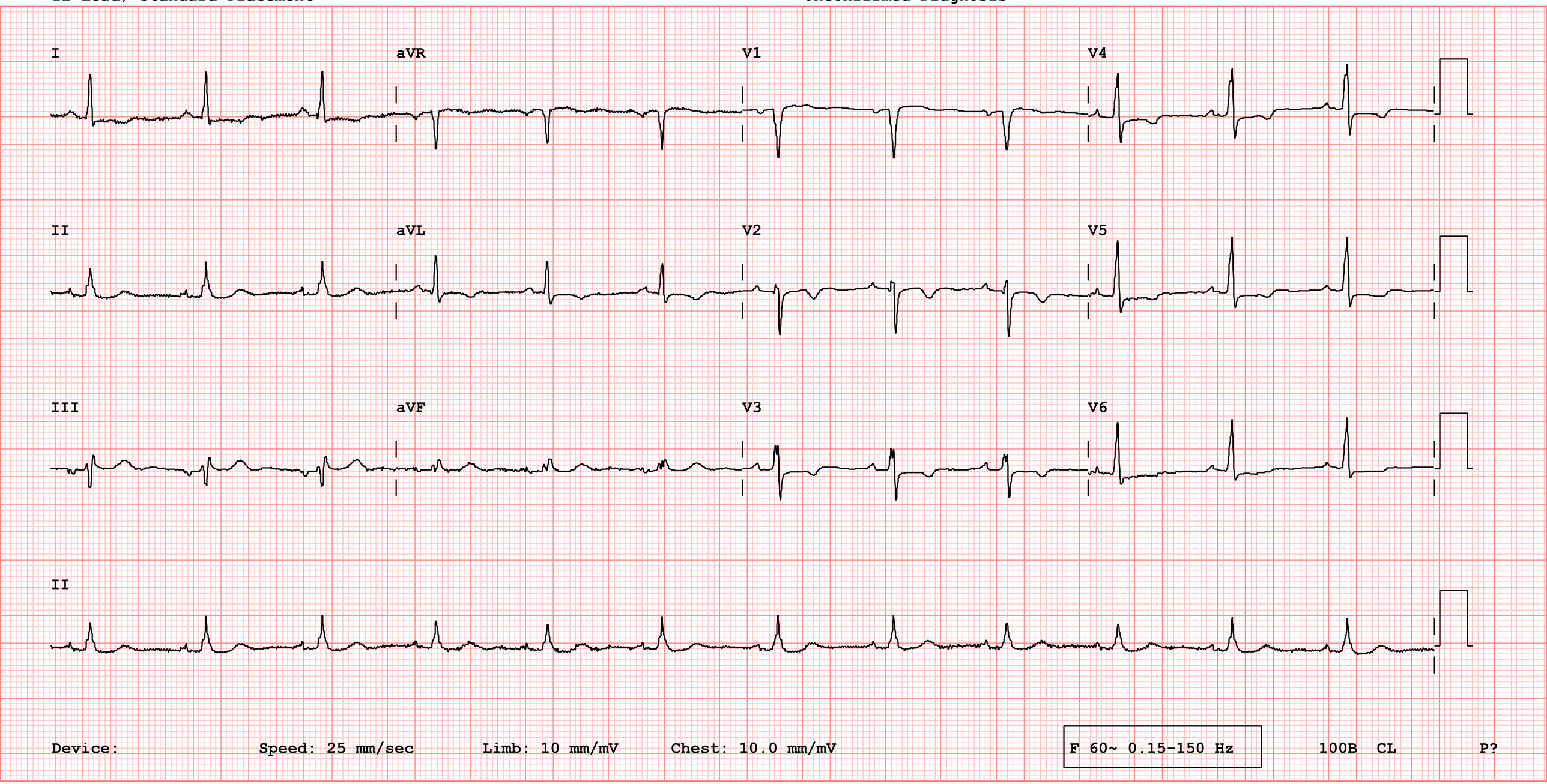
SRINIVASA HEART CENTRE,HNK,WGL.

Rate	73	. SINUS RHYTHM	normal P axis, V-rate 50- 99
RR	822	. BORDERLINE REPOLARIZATION ABNORMALITY	ST dep & abnormal T
PR	154		
QRSD	110		
QT	372		
QTcB	410		
QTcF	397		
--AXIS--			
P	-1		
QRS	32		
T	120		

- BORDERLINE ECG -

12 Lead; Standard Placement

Unconfirmed Diagnosis



Device: Speed: 25 mm/sec Limb: 10 mm/mV Chest: 10.0 mm/mV F 60~ 0.15-150 Hz 100B CL P?